SPARROW HEAD TOPOGRAPHY

EYE RING

MEDIAN CROWN STRIPE

LORES

LATERAL CROWN STRIPE

SUPRALORAL

SUPERCILIUM OR EYEBROW

POST-OCULAR STRIPE*

AURICULARS OR CHEEKS

CHIN

NAPE OR BACK OF NECK

THROAT

LATERAL THROAT STRIPE

MUSTACHE STRIPE

MALAR
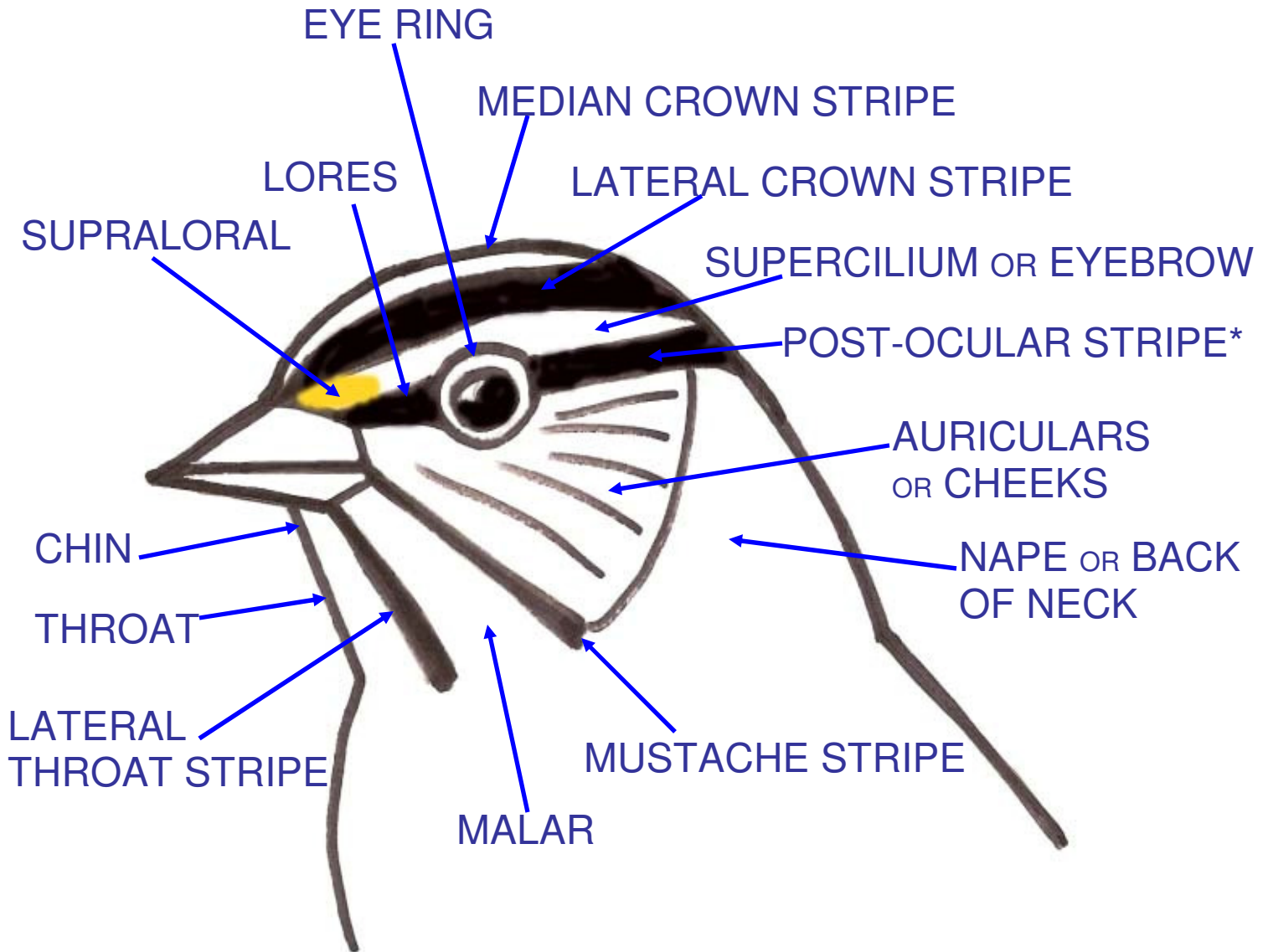
*A dark POST-OCULAR STRIPE combined with dark LORES make an EYELINE

By Adam Kent